

## Cardiac screening examination of the fetus: guidelines for performing the 'basic' and 'extended basic' cardiac scan

### INTRODUCTION

Congenital heart disease (CHD) is a leading cause of infant mortality, with an estimated incidence of about 4–13 per 1000 live births<sup>1–3</sup>. Between 1950 and 1994, 42% of infant deaths reported to the World Health Organization were attributable to cardiac defects<sup>4</sup>. Structural cardiac anomalies were also among the most frequently missed abnormalities by prenatal ultrasonography<sup>5,6</sup>. Prenatal detection of CHD may improve the pregnancy outcome of fetuses with specific types of cardiac lesions<sup>7–11</sup>.

Prenatal detection rates have varied widely for CHD<sup>12</sup>. Some of this variation can be attributed to examiner experience, maternal obesity, transducer frequency, abdominal scars, gestational age, amniotic fluid volume, and fetal position<sup>13,14</sup>. Continuous training of health-care professionals based on feedback, a low threshold for echocardiography referrals and convenient access to fetal heart specialists are particularly important factors that can improve the effectiveness of a screening program<sup>3,15</sup>. As one example, the major cardiac anomaly detection rate doubled after implementing a two-year training program at a medical facility in Northern England<sup>16</sup>.

The 'basic' and 'extended basic' cardiac ultrasound examinations are designed to maximize the detection of heart anomalies during a second-trimester scan<sup>17</sup>. These guidelines can be used for evaluating low-risk fetuses that are examined as a part of routine prenatal care<sup>18–20</sup>. This approach helps to identify fetuses at risk for genetic syndromes and provides useful information for patient counseling, obstetrical management and multidisciplinary care. Suspected heart anomalies will require more comprehensive evaluation using fetal echocardiography.

### GENERAL CONSIDERATIONS

#### Gestational age

The fetal cardiac examination is optimally performed between 18 and 22 weeks' menstrual age. Some anomalies may be identified during the late first and early second trimesters of pregnancy, especially when increased nuchal translucency is identified<sup>21–26</sup>. Some countries, however, do not offer a medical insurance system for financial

reimbursement of earlier scans at a time when more subtle cardiac defects may be undetectable or not present. Subsequent screening at 20–22 weeks' gestation is less likely to require an additional scan for completion of this evaluation, although many patients would prefer knowing about major defects at an earlier stage of pregnancy<sup>27</sup>. Many anatomic structures can still be satisfactorily visualized beyond 22 weeks, especially if the fetus is not prone.

Despite the well-documented utility of a four-chamber view, one should be aware of potential diagnostic pitfalls that can prevent timely detection of CHD<sup>28–30</sup>. Detection rates can be optimized by performing a thorough examination of the heart, recognizing that the four-chamber view is much more than a simple count of cardiac chambers, understanding that some lesions are not discovered until later pregnancy, and being aware that specific types of abnormalities (e.g. transposition of the great arteries or aortic coarctation) may not be evident from this scanning plane alone.

#### Technical factors

##### *Ultrasound transducer*

Higher-frequency probes will improve the likelihood of detecting subtle defects at the expense of reduced acoustic penetration. The highest possible transducer frequency should be used for all examinations, recognizing the trade-off between penetration and resolution. Harmonic imaging may provide improved images especially for patients with increased maternal abdominal wall thickness during the third trimester of pregnancy.<sup>31</sup>

##### *Imaging parameters*

Gray scale is still the basis of a reliable fetal cardiac scan. System settings should emphasize a high frame rate with increased contrast resolution. Low frame persistence, a single acoustic focal zone, and a relatively narrow image field should also be used for this purpose.

##### *Zoom and cine-loop*

Images should be magnified until the heart fills at least a third to one half of the display screen. If available, a

cine-loop feature can be used to assist the evaluation of ventricular septal defects and heart valve leaflets throughout the cardiac cycle.

## BASIC CARDIAC EXAMINATION

The basic cardiac screening examination relies on a four-chamber view of the fetal heart<sup>32,33</sup>. This view should not be mistaken for a simple chamber count because it involves a careful evaluation of specific criteria (Figure 1). Major elements for a basic examination of the fetal heart are shown in Table 1. A normal heart is usually no larger than one-third the area of the chest. Some views may reveal a small hypoechogenic rim around the fetal heart that can be mistaken for a pericardial effusion. An isolated finding of this type usually represents a normal variation<sup>34,35</sup>.

Cardiac rate and regular rhythm should be confirmed. The normal rate ranges from 120 to 160 beats per minute. Mild bradycardia is transiently observed in normal second-trimester fetuses. Fixed bradycardia, especially heart rates that remain below 110 beats per minute, requires timely evaluation for possible heart block. Repetitive heart rate decelerations during the third trimester can be caused by fetal distress. Occasional skipped beats are typically not associated with an increased risk of structural fetal heart disease. However, this finding may occur with clinically significant cardiac rate or rhythm disturbances as an indication for fetal echocardiography<sup>36</sup>. Mild tachycardia (> 160 beats per minute) can occur as a normal variant during fetal movement. Persistent tachycardia, however, should be further evaluated for possible fetal distress or more serious tachydysrhythmias.

The heart is normally deviated about  $45 \pm 20^\circ$  (2 standard deviations (SD)) toward the left side of the fetus (Figure 2)<sup>37</sup>. Careful attention should be given to cardiac axis and position because they can be



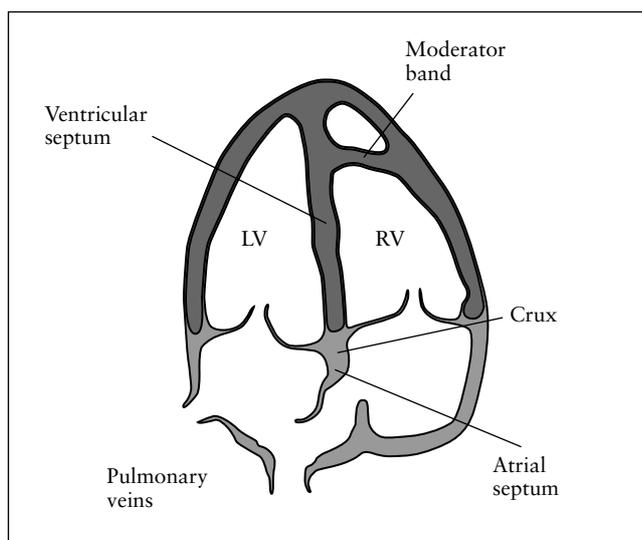

**Figure 1** Four-chamber view of the fetal heart. Key components of a normal four-chamber view include an intact interventricular septum and atrial septum primum. There is no disproportion between the left (LV) and right (RV) ventricles. A moderator band helps to identify the morphologic right ventricle. Note how the 'offset' atrioventricular septal valve leaflets insert into the crux. Reproduced with permission from: Lee W. American Institute of Ultrasound in Medicine. Performance of the basic fetal cardiac ultrasound examination. *J Ultrasound Med* 1998; 17: 601–607.

**Table 1** Basic cardiac screening examination. Adapted with permission from: Lee W. American Institute of Ultrasound in Medicine. Performance of the basic fetal cardiac ultrasound examination. *J Ultrasound Med* 1998; 17: 601–607

<i>General</i>	Normal cardiac situs, axis and position Heart occupies a third of thoracic area Majority of heart in left chest Four cardiac chambers present No pericardial effusion or hypertrophy
<i>Atria</i>	Atria approximately equal in size Foramen ovale flap in left atrium Atrial septum primum present
<i>Ventricles</i>	Ventricles about equal in size No cardiac wall hypertrophy Moderator band at right ventricular apex Ventricular septum intact (apex to crux)
<i>Atrioventricular valves</i>	Both atrioventricular valves open and move freely Tricuspid valve leaflet inserts on ventricular septum closer to the cardiac apex than to the mitral valve

easily evaluated even if the four-chamber view is not satisfactorily visualized<sup>38</sup>. Situs abnormalities should be suspected when the fetal heart and/or stomach is/are not found on the left side as well. Abnormal axis increases the risk of a cardiac malformation, especially involving the outflow tracts. This finding may be associated with a chromosomal anomaly. Some hearts are abnormally displaced from their usual position in the anterior left central chest. Abnormal cardiac position can be caused by a diaphragmatic hernia or space-occupying lesion, such as cystic adenomatoid malformation. Position abnormalities can also be secondary to fetal lung hypoplasia or agenesis.

Both atrial chambers normally appear similar in size and the foramen ovale flap should open into the left





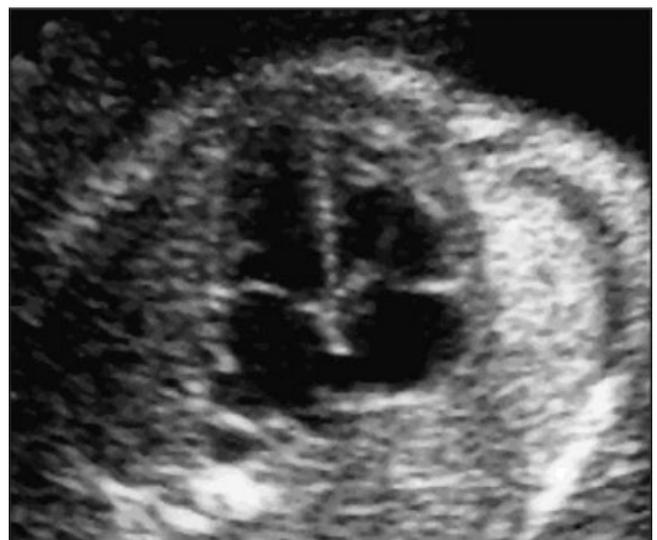

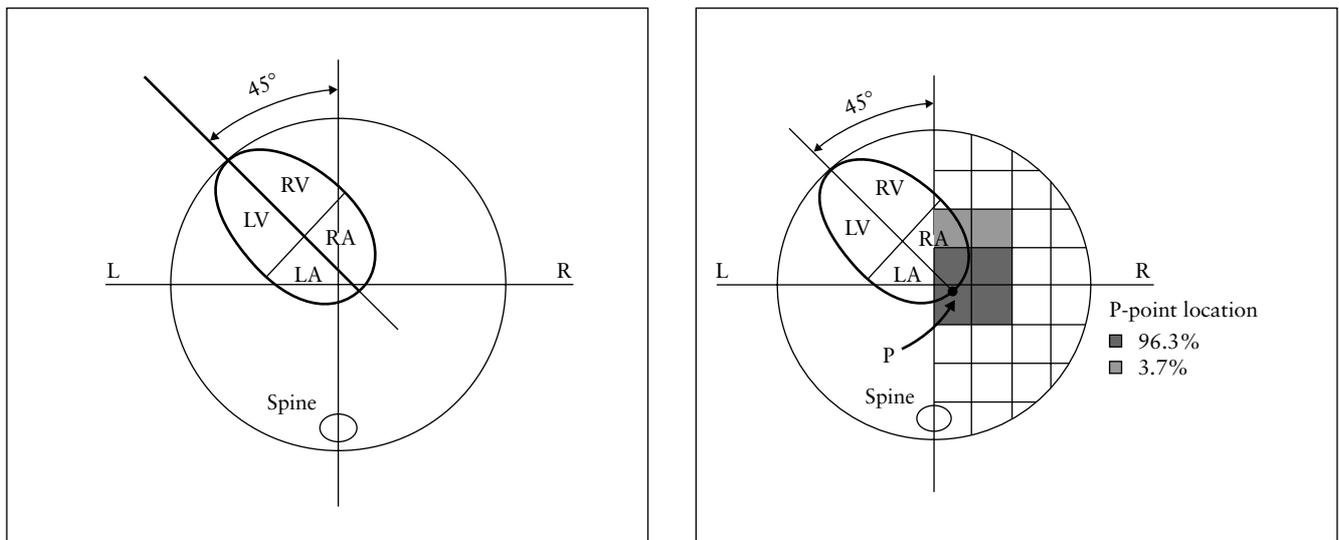

**Figure 2** Fetal cardiac axis and position. The cardiac axis can be measured from a four-chamber view of the fetal heart. A line through the interventricular axis is extended to the posterior border of the heart to produce point P, the location of which can be used to define fetal cardiac position. LA, left atrium; LV, left ventricle; RA, right atrium; RV, right ventricle. Adapted with permission from: Comstock CH. Normal fetal heart axis and position. *Obstet Gynecol* 1987; 70: 255–259.

atrium. Pulmonary veins can often be seen entering the left atrium. However, their identification should not be considered a mandatory part of a basic cardiac screening examination. The lower rim of atrial septal tissue, called the septum primum, should be present. A moderator band helps to identify the morphologic right ventricle. Both ventricles should also appear similar in size without evidence for thickened walls. Although mild ventricular disproportion can occur as a normal variant, hypoplastic left heart syndrome and aortic coarctation are important causes of this disparity<sup>39,40</sup>.

The ventricular septum should be carefully examined for cardiac wall defects from the apex to the crux. Septal wall defects may be difficult to detect when the transducer's angle of insonation is directly parallel to the ventricular wall. Under these circumstances, a defect may be falsely suspected because of acoustic 'drop-out' artifact. Small septal defects (1–2 mm) can be very difficult to confirm if the ultrasound imaging system fails to provide a sufficient degree of lateral resolution, especially if fetal size and position are unfavorable.

Two distinct atrioventricular valves (right-sided, tricuspid and left-sided, mitral) should be seen to open separately and freely. The septal leaflet of the tricuspid valve is inserted to the septum closer to the apex when compared to the mitral valve (i.e. normal offset). Abnormal alignment of the atrioventricular valves can be a key sonographic finding for cardiac anomalies such as atrioventricular septal defect.

#### EXTENDED BASIC CARDIAC EXAMINATION

If technically feasible, routine views of the outflow tracts should be attempted as part of an 'extended basic' cardiac screening examination. Evaluation of outflow tracts can increase the detection rates for

major cardiac malformations above those achievable by the four-chamber view alone<sup>41,42</sup>. Additional views to the basic cardiac examination are more likely to identify conotruncal anomalies such as tetralogy of Fallot, transposition of the great arteries, double outlet right ventricle, and truncus arteriosus.

An extended basic examination minimally requires that normal great vessels are approximately equal in size and that they cross each other at right angles from their origins as they exit from their respective ventricular chambers. Failure to confirm these findings in a well-visualized study warrants further evaluation.

#### Sonographic technique

The outflow tracts are usually obtained by angling the transducer toward the fetal head from a four-chamber view when the interventricular septum is tangential to the ultrasound beam (Figure 3). Another method for evaluating the outflow tracts has also been described for the fetus when the interventricular septum is perpendicular to the ultrasound beam<sup>43</sup>. This approach requires a four-chamber view of the heart where the probe is rotated until the left ventricular outflow tract is seen. Once this view is obtained, the transducer is rocked cephalad until the pulmonary arterial outflow tract is observed in a plane that is perpendicular to the aorta.

Yoo *et al.* have also described a 'three-vessel view' to evaluate the pulmonary artery, ascending aorta, and superior vena cava in relation to their relative sizes and relationships (Figure 4)<sup>44,45</sup>. Others have used this view to emphasize vascular relationships to the fetal trachea as well<sup>46,47</sup>.

#### Left ventricular outflow tract

The left ventricular outflow tract (LVOT) view confirms the presence of a great vessel originating from the left



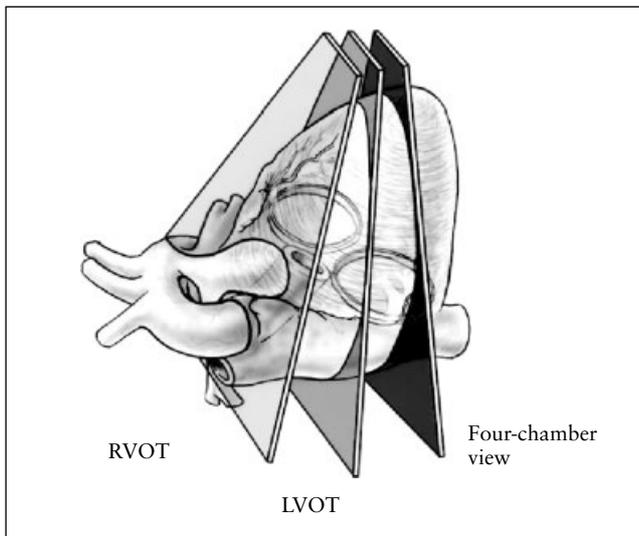

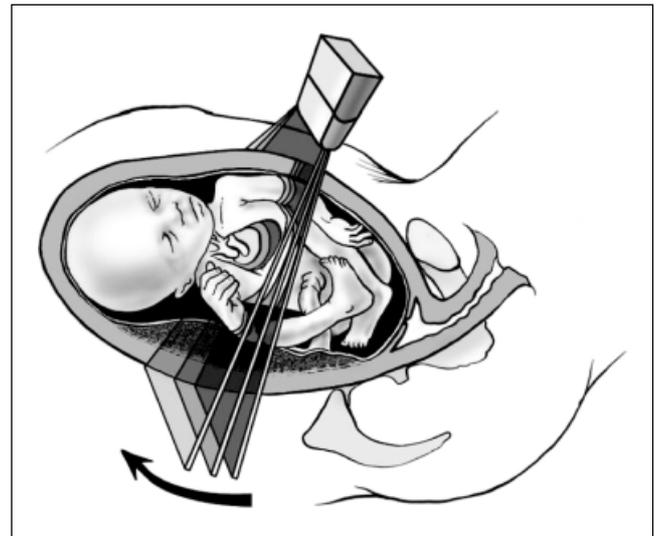

**Figure 3** Fetal heart scanning technique. The four-chamber view of the heart is obtained from an axial scanning plane across the fetal thorax. Corresponding views of the left (LVOT) and right (RVOT) ventricular outflow tracts are found by angling the transducer toward the fetal head. Reproduced with permission from: Lee W. American Institute of Ultrasound in Medicine. Performance of the basic fetal cardiac ultrasound examination. *J Ultrasound Med* 1998; 17: 601–607.



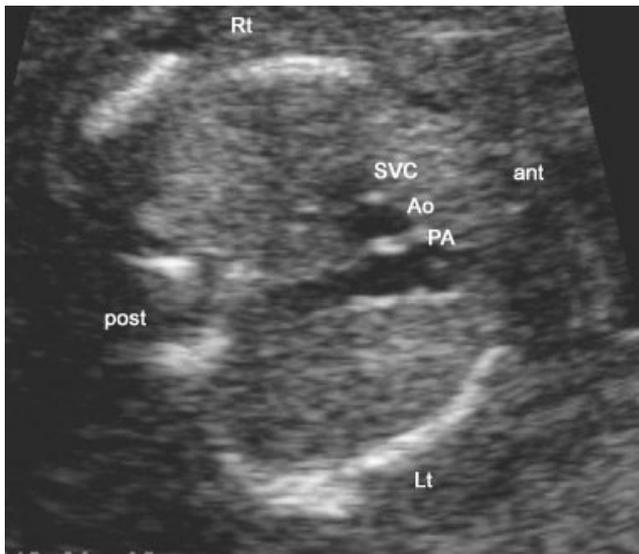

**Figure 4** Three-vessel view of the fetal heart. This view demonstrates the relationship of the pulmonary artery (PA), aorta (Ao) and superior vena cava (SVC) in the upper mediastinum. Note the alignment as well as the relative sizes of the three vessels. The pulmonary artery has the largest diameter and is the most anterior vessel while the superior vena cava is the smallest and the most posterior. ant, anterior; Lt, left; post, posterior; Rt, right. Image courtesy of Dr J. S. Carvalho.

ventricle (Figure 5). Continuity should be documented between the anterior aortic wall and ventricular septum. The aortic valve moves freely and should not be thickened. When the LVOT is truly the aorta, it should even be possible to trace the vessel into its arch, from which three arteries originate into the neck. However, identification of these aortic arch vessels should not be considered as a routine part of the extended basic cardiac examination. The LVOT view may help to identify ventricular septal defects and conotruncal abnormalities that are not seen during the basic cardiac examination alone.

#### *Right ventricular outflow tract*

A view of the right ventricular outflow tract (RVOT) documents the presence of a great vessel from a morphologic right ventricle with a moderator band (Figure 6). The pulmonary artery normally arises from the right ventricle and courses toward the left of the more posterior ascending aorta. It is usually slightly larger than the aortic root during fetal life and crosses the ascending aorta at about a 70° angle just above its origin.

The pulmonary arterial valves move freely and should not be thickened. The RVOT can be confirmed as a pulmonary artery only if its distal end appears bifurcated, although this division cannot always be seen owing to fetal position. The distal pulmonary artery normally divides toward the left side into a ductus arteriosus that continues into the descending aorta. The right side branches into the right pulmonary artery.

A large obstetrical ultrasound survey of over 18 000 fetuses examined the standardized practice of incorporating a basic cardiac examination into the routine 30 minutes<sup>48</sup>. When technically feasible, an extended basic evaluation of the outflow tracts was also attempted. Of the studies that included an adequate four-chamber view, most of them (93%) were associated with satisfactory evaluation of the outflow tracts. Non-visualization rates were: left ventricular outflow tract, 4.2%; right ventricular outflow tract, 1.6%; both outflow tracts, 1.3%.

#### **FETAL ECHOCARDIOGRAM**

A fetal echocardiogram should be performed if recognized risk factors raise the likelihood of congenital heart disease beyond what would be expected for a low-risk screening population. Unfortunately, a high proportion of prenatally detectable cases of congenital heart disease



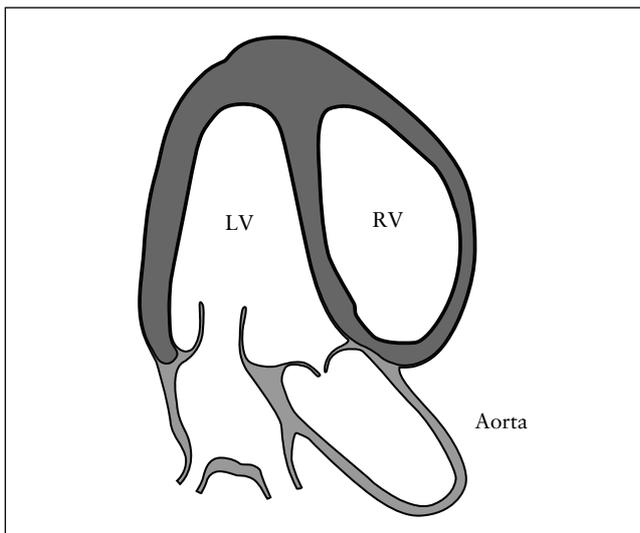

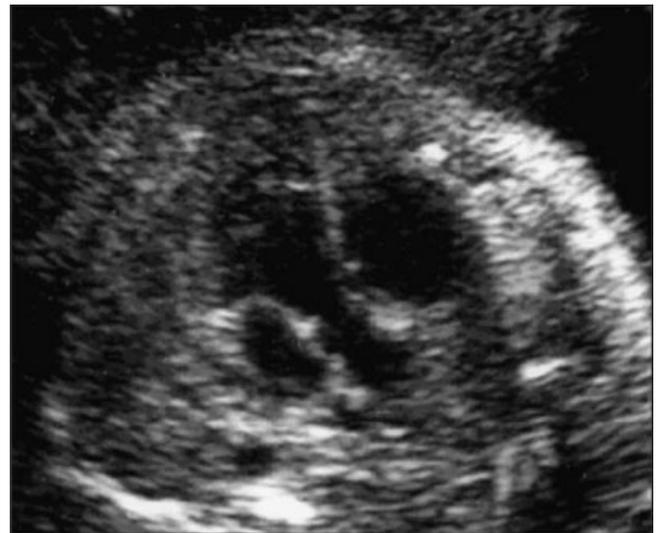

**Figure 5** Left ventricular outflow tract (LVOT). This view demonstrates a great artery that exits the left ventricle. The aortic valve leaflets should be freely moving and not thickened. LV, left ventricle; RV, right ventricle. Reproduced with permission from: Lee W. American Institute of Ultrasound in Medicine. Performance of the basic fetal cardiac ultrasound examination. *J Ultrasound Med* 1998; 17: 601–607.



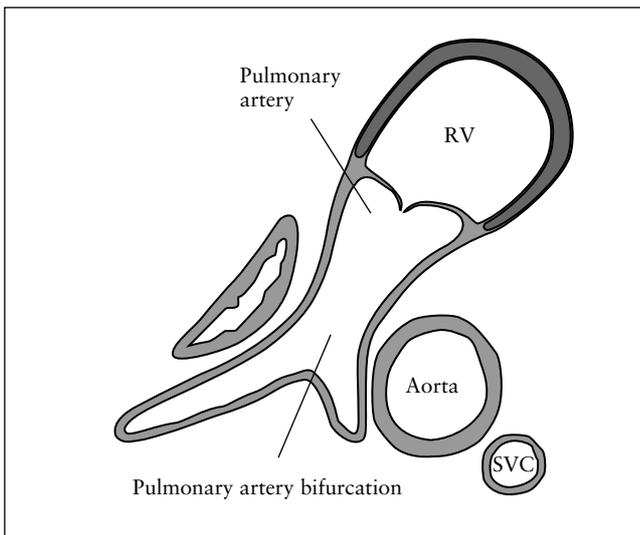

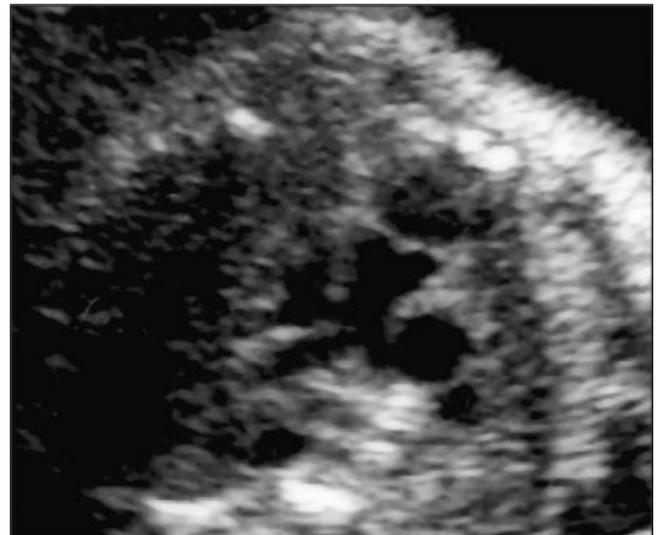

**Figure 6** Right ventricular outflow tract (RVOT). This view emphasizes that a great vessel can be seen exiting the morphologic right ventricle (RV). The bifurcation is not always clearly seen in this manner. Note that the RVOT exits the ventricle at about 70° to the aortic outflow tract. Occasionally, the right superior vena cava (SVC) will be seen as the most posterior vessel. Adapted with permission from: Lee W. American Institute of Ultrasound in Medicine. Performance of the basic fetal cardiac ultrasound examination. *J Ultrasound Med* 1998; 17: 601–607.

occurs in patients without any risk factors or extra-cardiac anomalies<sup>49</sup>. Specific details of this specialized procedure are not within the scope of this article. Healthcare practitioners, however, should be familiar with some of the reasons why patients could be referred for this comprehensive evaluation (Table 2)<sup>50</sup>. As an example, increased nuchal translucency of greater than 3.5 mm at 11–14 weeks' gestation, is an indication for a detailed cardiac evaluation even if this measurement subsequently falls into the normal range later in pregnancy<sup>51–54</sup>.

Fetal echocardiography should be performed by specialists who are familiar with the prenatal diagnosis of congenital heart disease. In addition to information

provided by the basic screening examination, a detailed analysis of cardiac structure and function may further characterize viscerotrial situs, systemic and pulmonary venous connections, foramen ovale mechanism, atrioventricular connections, ventriculoarterial connections, great vessel relationships and sagittal views of the aortic and ductal arches.

Advanced sonographic techniques can be used to study the heart. For example, Doppler ultrasonography can measure blood flow velocity or identify abnormal flow patterns across valves and within heart chambers. M-mode echocardiography also offers an important method for analyzing cardiac dysrhythmias, suspected ventricular dysfunction, and abnormal wall thickness.

Table 2 Common indications for fetal echocardiography

<b>Maternal indications</b>	
Family history	First-degree relative of proband
Pre-existing metabolic disease	Diabetes Phenylketonuria
Maternal infections	Parvovirus B19 Rubella Coxsackie
Cardiac teratogen exposure	Retinoids Phenytoin Carbamazepine Lithium carbonate Valproic acid
Maternal antibodies	Anti-Ro (SSA) Anti-La (SSB)
<b>Fetal indications</b>	
Suspected fetal heart anomaly	
Abnormal fetal karyotype	
Major extracardiac anomaly	
Abnormal nuchal translucency	≥ 3.5 mm before 14 weeks' gestation
Fetal cardiac rate or rhythm disturbances	Persistent bradycardia Persistent tachycardia Persistent irregular heart rhythm

## REFERENCES

1. Ferencz C, Rubin JD, McCarter RJ, Brenner JI, Neill CA, Perry LW, Hepner SI, Downing JW. Congenital heart disease: prevalence at livebirth. The Baltimore-Washington infant study. *Am J Epidemiol* 1985; **121**: 31–36.
2. Meberg A, Otterstad JE, Froland G, Lindberg H, Sorland SJ. Outcome of congenital heart defects – a population-based study. *Acta Paediatr* 2000; **89**: 1344–1351.
3. Cuneo BF, Curran LF, Davis N, Elrad H. Trends in prenatal diagnosis of critical cardiac defects in an integrated obstetric and pediatric cardiac imaging center. *J Perinatol* 2004; **24**: 674–678.
4. Rosano A, Botto LD, Botting B, Mastroiacovo P. Infant mortality and congenital anomalies from 1950 to 1994: an international perspective. *J Epidemiol Community Health* 2000; **54**: 660–666.
5. Crane JP, LeFevre ML, Winborn RC, Evans JK, Ewigman BG, Bain RP, Frigoletto FD, McNellis D. A randomized trial of prenatal ultrasonographic screening: impact on the detection, management, and outcome of anomalous fetuses. The RADIUS Study Group. *Am J Obstet Gynecol* 1994; **171**: 392–399.
6. Abu-Harb M, Hey E, Wren C. Death in infancy from unrecognized congenital heart disease. *Arch Dis Child* 1994; **71**: 3–7.
7. Bonnet D, Coltri A, Butera G, Fermont L, Le Bidois J, Kachaner J, Sidi D. Detection of transposition of the great arteries in fetuses reduces neonatal morbidity and mortality. *Circulation* 1999; **99**: 916–918.
8. Tworetzky W, McElhinney DB, Reddy VM, Brook MM, Hanley FL, Silverman NH. Improved surgical outcome after fetal diagnosis of hypoplastic left heart syndrome. *Circulation* 2001; **103**: 1269–1273.
9. Andrews R, Tulloh R, Sharland G, Simpson J, Rollings S, Baker E, Qureshi S, Rosenthal E, Austin C, Anderson D. Outcome of staged reconstructive surgery for hypoplastic left heart syndrome following antenatal diagnosis. *Arch Dis Child* 2001; **85**: 474–477. Erratum in *Arch Dis Child* 2002; **86**: 313.
10. Franklin O, Burch M, Manning N, Sleeman K, Gould S, Archer N. Prenatal diagnosis of coarctation of the aorta improves survival and reduces morbidity. *Heart* 2002; **87**: 67–69.
11. Tworetzky W, Wilkins-Haug L, Jennings RW, van der Velde ME, Marshall AC, Marx GR, Colan SD, Benson CB, Lock JE, Perry SB. Balloon dilation of severe aortic stenosis in the fetus: potential for prevention of hypoplastic left heart syndrome: candidate selection, technique, and results of successful intervention. *Circulation* 2004; **110**: 2125–2131.
12. Simpson LL. Screening for congenital heart disease. *Obstet Gynecol Clin North Am* 2004; **31**: 51–59.
13. DeVore G, Medearis AL, Bear MB, Horenstein J, Platt LD. Fetal echocardiography: factors that influence imaging of the fetal heart during the second trimester of pregnancy. *J Ultrasound Med* 1993; **12**: 659–663.
14. Sharland GK, Allan LD. Screening for congenital heart disease prenatally. Results of a 2 1/2-year study in the South East Thames Region. *Br J Obstet Gynaecol* 1992; **99**: 220–225.
15. Carvalho JS, Mavrides E, Shinebourne EA, Campbell S, Thilaganathan B. Improving the effectiveness of routine prenatal screening for major congenital heart defects. *Heart* 2002; **88**: 387–391.
16. Hunter S, Heads A, Wyllie J, Robson S. Prenatal diagnosis of congenital heart disease in the northern region of England: benefits of a training programme for obstetric ultrasonographers. *Heart* 2000; **84**: 294–298.
17. Lee W. American Institute of Ultrasound in Medicine. Performance of the basic fetal cardiac ultrasound examination. *J Ultrasound Med* 1998; **17**: 601–607. Erratum in *J Ultrasound Med* 1998; **17**: 796.
18. American Institute of Ultrasound in Medicine. Guidelines for the performance of the antepartum obstetrical ultrasound examination. *J Ultrasound Med* 2003; **22**: 1116–1125.
19. American College of Radiology. ACR practice guideline for the performance of antepartum obstetrical ultrasound. In *Practice Guidelines & Technical Standards*. ACR: Reston, VA, 2004; 689–695.
20. American College of Obstetricians and Gynecologists. ACOG Practice Bulletin. Ultrasonography in pregnancy. *Obstet Gynecol* 2004; **104**: 1449–1458.
21. Achiron R, Rotstein Z, Lipitz S, Mashiach S, Hegesh J. First-trimester diagnosis of fetal congenital heart disease by transvaginal ultrasonography. *Obstet Gynecol* 1994; **84**: 69–72.
22. Yagel S, Weissman A, Rotstein Z, Manor M, Hegesh J, Anteby E, Lipitz S, Achiron R. Congenital heart defects: natural course and *in utero* development. *Circulation* 1997; **96**: 550–555.
23. Rustico MA, Benettoni A, D'Ottavio G, Fischer-Tamaro L, Conoscenti GC, Meir Y, Natale R, Bussani R, Mandruzato GP. Early screening for fetal cardiac anomalies by transvaginal echocardiography in an unselected population: the role of operator experience. *Ultrasound Obstet Gynecol* 2000; **16**: 614–619.
24. Carvalho JS. Fetal heart scanning in the first trimester. *Prenat Diagn* 2004; **24**: 1060–1067.
25. Carvalho JS, Moscoso G, Tekay A, Campbell S, Thilaganathan B, Shinebourne EA. Clinical impact of first and early second trimester fetal echocardiography on high risk pregnancies. *Heart* 2004; **90**: 921–926.
26. Huggon IC, Ghi T, Cook AC, Zosmer N, Allan LD, Nicolaides KH. Fetal cardiac abnormalities identified prior to 14 weeks' gestation. *Ultrasound Obstet Gynecol* 2002; **20**: 22–29.
27. Schwarzler P, Senat MV, Holden D, Bernard JP, Masroor T, Ville Y. Feasibility of the second-trimester fetal ultrasound examination in an unselected population at 18, 20 or 22 weeks of pregnancy: a randomized trial. *Ultrasound Obstet Gynecol* 1999; **14**: 92–97.
28. Tegnander E, Eik-Nes SH, Johansen OJ, Linker DT. Prenatal detection of heart defects at the routine fetal examination at 18 weeks in a non-selected population. *Ultrasound Obstet Gynecol* 1995; **5**: 372–380.

29. Chaoui R. The four-chamber view: four reasons why it seems to fail in screening for cardiac abnormalities and suggestions to improve detection rate. *Ultrasound Obstet Gynecol* 2003; **22**: 3–10.
30. Tegnander E, Eik-Nes SH, Linker DT. Incorporating the four-chamber view of the fetal heart into the second-trimester routine fetal examination. *Ultrasound Obstet Gynecol* 1994; **4**: 24–28.
31. Paladini D, Vassallo M, Tartaglione A, Lapadula C, Martinelli P. The role of tissue harmonic imaging in fetal echocardiography. *Ultrasound Obstet Gynecol* 2004; **23**: 159–164.
32. Allan LD, Crawford DC, Chita SK, Tynan MJ. Prenatal screening for congenital heart disease. *Br Med J* 1986; **292**: 1717–1719.
33. Copel JA, Pilu G, Green J, Hobbins JC, Kleinman CS. Fetal echocardiographic screening for congenital heart disease: the importance of the four-chamber view. *Am J Obstet Gynecol* 1987; **157**: 648–655.
34. Di Salvo DN, Brown DL, Doubilet PM, Benson CB, Frates MC. Clinical significance of isolated fetal pericardial effusion. *J Ultrasound Med* 1994; **13**: 291–293.
35. Yoo SJ, Min JY, Lee YH. Normal pericardial fluid in the fetus: color and spectral Doppler analysis. *Ultrasound Obstet Gynecol* 2001; **18**: 248–252.
36. Copel JA, Liang RI, Demasio K, Ozeren S, Kleinman CS. The clinical significance of the irregular fetal heart rhythm. *Am J Obstet Gynecol* 2000; **182**: 813–817.
37. Comstock CH. Normal fetal heart axis and position. *Obstet Gynecol* 1987; **70**: 255–259.
38. Smith RS, Comstock CH, Kirk JS, Lee W. Ultrasonographic left cardiac axis deviation: a marker for fetal anomalies. *Obstet Gynecol* 1995; **85**: 187–191.
39. Sharland GK, Chan KY, Allan LD. Coarctation of the aorta: difficulties in prenatal diagnosis. *Br Heart J* 1994; **71**: 70–75.
40. Kirk JS, Comstock CH, Lee W, Smith RS, Riggs TW, Weinhouse E. Fetal cardiac asymmetry: a marker for congenital heart disease. *Obstet Gynecol* 1999; **93**: 189–192.
41. Bromley B, Estroff JA, Sanders SP, Parad R, Roberts D, Frigoletto FD Jr, Benacerraf BR. Fetal echocardiography: accuracy and limitations in a population at high and low risk for heart defects. *Am J Obstet Gynecol* 1992; **166**: 1473–1481.
42. Yoo S-J, Lee Y-H, Kim ES, Ryu HM, Kim MY, Choi H-K, Cho KS, Kim A. Three-vessel view of the fetal upper mediastinum: an easy means of detecting abnormalities of the ventricular outflow tracts and great arteries during obstetric screening. *Ultrasound Obstet Gynecol* 1997; **9**: 173–182.
43. Yoo S-J, Lee Y-H, Cho KS. Abnormal three-vessel view on sonography: a clue to the diagnosis of congenital heart disease in the fetus. *AJR Am J Roentgenol* 1999; **172**: 825–830.
44. Kirk JS, Riggs TW, Comstock CH, Lee W, Yang SS, Weinhouse E. Prenatal screening for cardiac anomalies: the value of routine addition of the aortic root to the four-chamber view. *Obstet Gynecol* 1994; **84**: 427–431.
45. DeVore G. The aortic and pulmonary outflow tract screening examination in the human fetus. *J Ultrasound Med* 1992; **11**: 345–348.
46. Vinals F, Heredia F, Giuliano A. The role of the three vessels and trachea view (3VT) in the diagnosis of congenital heart defects. *Ultrasound Obstet Gynecol* 2003; **22**: 358–367.
47. Yagel S, Arbel R, Anteby EY, Raveh D, Achiron R. The three vessels and trachea view (3VT) in fetal cardiac scanning. *Ultrasound Obstet Gynecol* 2002; **20**: 340–345.
48. Vettraino IM, Lee W, Bronsteen RA, Comstock CH. Sonographic evaluation of the ventricular cardiac outflow tracts. Letter to the Editor. *J Ultrasound Med* 2005; **24**: 566.
49. Stumpflen I, Stumpflen A, Wimmer M, Bernaschek G. Effect of detailed fetal echocardiography as part of routine prenatal ultrasonographic screening on detection of congenital heart disease. *Lancet* 1996; **348**: 854–857.
50. Small M, Copel JA. Indications for fetal echocardiography. *Pediatr Cardiol* 2004; **25**: 210–222.
51. Hyett J, Moscoso G, Papapanagiotou G, Perdu M, Nicolaidis KH. Abnormalities of the heart and great arteries in chromosomally normal fetuses with increased nuchal translucency thickness at 11–13 weeks of gestation. *Ultrasound Obstet Gynecol* 1996; **7**: 245–250.
52. Hyett JA, Perdu M, Sharland GK, Snijders RS, Nicolaidis KH. Increased nuchal translucency at 10–14 weeks of gestation as a marker for major cardiac defects. *Ultrasound Obstet Gynecol* 1997; **10**: 242–246.
53. Mavrides E, Cobian-Sanchez F, Tekay A, Moscoso G, Campbell S, Thilaganathan B, Carvalho JS. Limitations of using first-trimester nuchal translucency measurement in routine screening for major congenital heart defects. *Ultrasound Obstet Gynecol* 2001; **17**: 106–110.
54. Ghi T, Huggon IC, Zosmer N, Nicolaidis KH. Incidence of major structural cardiac defects associated with increased nuchal translucency but normal karyotype. *Ultrasound Obstet Gynecol* 2001; **18**: 610–614.

## ACKNOWLEDGMENTS

These guidelines were developed under the auspices of the ISUOG Education Committee. Chair: Professor Sturla Eik-Nes, National Center for Fetal Medicine, Trondheim, Norway.

**Appreciation is particularly extended to specialty consultants who contributed to this project:**

**Dr W. Lee, Task Force Chair**

*William Beaumont Hospital, Royal Oak, MI, USA*

**Dr J. S. Carvalho**

*Royal Brompton and St. George's Hospitals, London, UK*

**Professor R. Chaoui**

*Center for Prenatal Diagnosis and Human Genetics, Berlin, Germany*

**Dr J. Copel**

*Yale University School of Medicine, New Haven, CT, USA*

**Professor K. Hecher**

*University Medical Centre, Hamburg-Eppendorf, Germany*

**Professor D. Paladini**

*University Federico II, Naples, Italy*

**Copies of this document will be available at:**  
<http://www.isuog.org>

ISUOG Secretariat  
Unit 4, Blythe Mews  
Blythe Road  
London W14 0HW, UK  
e-mail: [info@isuog.org](mailto:info@isuog.org)